

Korean J Parasitol Vol. 53, No. 5: 647-651, October 2015 http://dx.doi.org/10.3347/kjp.2015.53.5.647

Infections of Larval Stages of *Dicrocoelium dendriticum* and *Brachylaima* sp. in Brown Garden Snail, *Helix aspersa*, in Turkey

Mustafa Köse^{1,*}, Mustafa Eser¹, Kürşat Kartal², Mehmet Fatih Bozkurt³

¹Department of Parasitology, Faculty of Veterinary Medicine, Afyon Kocatepe University, 03200-Afyonkarahisar, Turkey; ²Department of Parasitology, Institute of Health Sciences, Afyon Kocatepe University, 03200-Afyonkarahisar, Turkey; ³Department of Pathology, Faculty of Veterinary Medicine, Afyon Kocatepe University, 03200-Afyonkarahisar, Turkey

Abstract: The aim of this study was to determine the presence and prevalence of larval stages of *Dicrocoelium dendriticum* and *Brachylaima* sp. in the first intermediate host, a species of land snail, *Helix aspersa*, in Turkey. A total of 211 snails were collected in April-May 2014 from pastures in Mersin District. Larval stages of *D. dendriticum* were identified under a light microscope. Hepatopancreas from naturally infected *H. aspersa* snails were examined histologically. The prevalence of larval stages of *D. dendriticum* and *Brachylaima* sp. in *H. aspersa* snails was found to be 2.4% and 1.9%, respectively, in Mersin, Turkey. Cercariae were not matured in sporocysts at the beginning of April; however, it was observed that cercariae matured and started to leave sporocysts by early-May. Thus, it was concluded that *H. aspersa* acts as an intermediate host to *D. dendriticum* in and *Brachylaima* sp. in Mersin, Turkey. A digenean trematode *Brachylaima* sp. was seen for the first time in Turkey.

Key words: Dicrocoelium dendriticum, Brachylaima sp., trematode, snail, Helix aspersa, Turkey

The brown garden snail, *Helix aspersa* Müller, 1774, which is serving as the first intermediate host for *Dicrocoelium dendriticum* (Rudolphi, 1819) Looss, 1899 (Digenea: Dicrocoeliidae) and *Brachylaima* (Dujarjin, 1843) sp., distributed in Western Europe, Britain, and along borders of the Mediterranean and Black Sea. It has been introduced into New Zealand, Australia, South Africa, Mexico, Chile, Argentina, Haiti, and the Atlantic Islands [1].

The lancet liver fluke, *D. dendriticum*, lives in the bile duct and gall bladder of domestic and wild ruminants; however, it rarely affects other animals and humans with low specificity [2-4]. The life cycle of *D. dendriticum* involves several land snails as the first intermediate host, miscellaneous species of ants as the second intermediate host, and especially ruminants as the definitive host. The larval stages of *D. dendriticum* evolve in about 3-4 months in snails from the miracidia which pass into the snails with the eggs, to first and second generation

© 2015, Korean Society for Parasitology and Tropical Medicine This is an Open Access article distributed under the terms of the Creative Commons Attribution Non-Commercial License (http://creativecommons.org/licenses/by-nc/3.0) which permits unrestricted non-commercial use, distribution, and reproduction in any medium, provided the original work is properly cited. sporocysts. Numerous cercariae develop in the second generation sporocysts [5,6]. It was initially reported that *H. aspersa* serves as a first intermediate host for *D. dendriticum* in the vicinity of Izmir, Turkey. It has also been reported that the second generation sporocysts and cercariae were common with the rate of 0.97% [7].

Dicrocoeliosis is a widespread parasitic disease in grazing animals worldwide. The infection is common in Europe, Asia, North Africa, and America, where the local conditions are suitable for particular species of earth snails and ants as intermediate hosts [8]. The infection is also common in sheep [9-13], goats [10,12,14], cattle [15], equids [16,17], rabbits [18], and humans [19-21] in Turkey. The disease causes severe economic losses, in terms of milk and meat production, due to liver function impairment. It can be fatal on rare occasions [2,4].

Brachylaima (Dujarjin, 1843) spp. are digenean trematodes of mammals and birds. Land snails serve as the first and second intermediate hosts [22]. *Brachylaima* spp. have been previously reported from various countries around the world. It has been reported that the genus *Brachylaima* contains at least 72 species of which only one is zoonotic [23]. *Brachylaima cribbi* has been demonstrated in Australia, where 3 human cases have been reported [24,25]. The presence of larval stages of

Received 22 April 2015, revised 31 July 2015, accepted 19 August 2015.
*Corresponding author (mkose@aku.edu.tr)

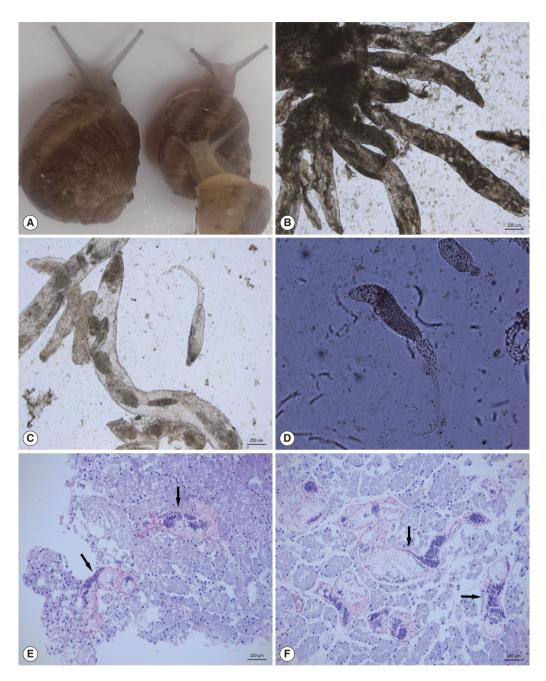

Fig. 1. The intermediate host and larval stages of *D. dendriticum*. (A) *Helix aspersa*. (B) Second generation sporocysts (daughter sporocysts). (C) Sporocysts and cercariae. (D) Cercariae. (E) Section of digestive gland infected by cercariogenic sporocysts with the longitudinally sectioned cercariae (arrow). (F) Section of a digestive gland heavily infected by cercariogenic sporocysts (arrow).

Brachylaima in edible snail species is important for food hygiene. It has been already known that the brown garden snail, *H. aspersa*, is the first intermediate host of *Brachylaima* spp. in Australia and Spain [22,26-28].

Although the larval stages of *D. dendriticum* have been previously reported, *Brachylaima* spp. have not been studied in Turkey. Thus, this study aimed at determining the presence and

prevalence of both trematode species in the brown garden snail.

A total of 211 snails, *H. aspersa* (Fig. 1A), were collected from the pastures rearing sheep with dicrocoeliosis in Mersin District, Turkey. Among them, 101 snails were collected in April, and 110 were collected in May 2014. Snails were anesthetized by injection of a sterile 50 mM magnesium chloride (MgCl₂). Anesthetized snails were dissected by removing their shell. The

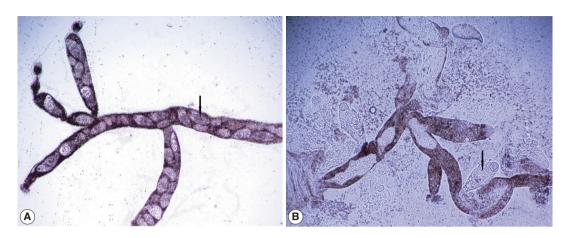

Fig. 2. Larval stages of Brachylaima spp. (A) Highly branched cercariogenic sporocyst. (B) Sporocysts and cercariae (arrow).

internal organs were then inspected for the presence of sporocysts and cercariae using stereomicroscope (Nikon-SMZ800). Particular attention was given to the digestive gland and hepatopancreas. The larval stages were identified under the light microscope (Nikon-Eclipse 80i - DS-5M-L1). The hepatopancreas and digestive gland were removed from some infected snails with larval trematodes, and they were fixed in 10% buffered formalin for 24-48 hr. The histopathological samples (4-5 µm in thickness) of snails were observed under a light microscope after the standard making process of histological samples.

The second generation sporocysts (daughter sporocysts) and cercariae of D. dendriticum were observed in the digestive gland and hepatopancreas of 5 (2.4%) of 211 H. aspersa snails. Among 101 collected snails in April showed that only 2 of them had sporocysts having immature cercariae (Fig. 1B), whereas among 110 collected snails in May, 3 snails had sporocysts having mature cercariae (Fig. 1C) and free cercariae (Fig. 1D). In infected H. aspersa snails, a great part of the digestive gland and hepatopancreas were extensively replaced by sporocysts, with the loss of normal tissue architecture in the areas directly affected by parasite (Fig. 1E, F). The branched sporocysts of a Brachylaima sp. were observed in the digestive gland of 4 (1.9%) snails. Only 1 snail had mature spocysts (Fig. 2A) in April; however, mature sporocysts and free cercariae (Fig. 2B) were observed in 3 snails in May. Highly branched sporocysts occupied a large part of the digestive gland in heavily infected snails. We also observed that some snails contained various stages of developmental forms of D. dendriticum and Brachylaima sp. A digenean trematode Brachylaima sp. was seen for the first time in Turkey.

In this study, the presence of larval stages of D. dendriticum and Brachylaima sp. in 211 H. aspersa snails was shown in the vicinity of Mersin District in the Mediterranean coast of Turkey and the prevalences were 2.4% and 1.9%, respectively. Previously, dicrocoeliid larval stages were reported in the same snail species with prevalence of 0.97% in the district of Izmir located in the Aegean coast of Turkey [7]. Our study is the second to investigate the larval stages of D. dendriticum in H. aspersa snails in Turkey. Gürelli et al. [29] reported dicrocoeliid larval stages in Helix lucorum snails with the prevalence of 27.6% in Kastamonu District in the Black Sea region, Turkey. The first intermediate host and prevalences for dicrocoeliid species reported at the Southern Part of Marmara region were as follows: Helicella itala 5.7%, Helicella candicans 4.3%, Helicopsis derbentina 4.0%, Monacha carthusiana 2.8%, Helicopsis krynickii 2.6%, Cernuella virgata 1.0%, Cochlicella acuta 0.4%, and Trochoidea pyramidata 0.2% [30]. Previous studies conducted in Turkey did not mention the presence of Brachylaima larval stages in H. aspersa and other snails. To our knowledge, this is the first that shows the presence of a Brachylaima sp. in Turkey. In Spain, H. aspersa snails were previously reported to be an intermediate host for Brachylaima aspersae [27, 28] and B. cribbi, a zoonotic species in south Australia [23].

H. aspersa snails collected in early April contained the second generation of sporocysts with germinal masses possessing the silhouette of cercariae or immature cercariae. At the late of April and May, collected snails were found to be infected with sporocysts having cercariae and free cercariae. Asexual development of *D. dendriticum* takes place within the snail, producing cercariae after 5-11 weeks [5,6]. Therefore, the snails may have been infected in autumn of the previous year or at the beginning of March in the current year.

It was concluded that *H. aspersa* acts as the first intermediate host of *D. dendriticum* and a *Brachylaima* sp. in Mersin District of Turkey, and cercariae become mature stage and leave the first intermediate host in May in this district. Moreover, in this study, some snails contained various stages of the developmental forms of *D. dendriticum* and *Brachylaima* sp. which are reported for the first time in Turkey.

ACKNOWLEDGMENTS

The authors would like to thank Mr. Hayri Ertuğrul Cete who helped collecting live snails from pastures.

CONFLICT OF INTEREST

The authors declare that there is no conflict of interests in this study.

REFERENCES

- 1. Burch JB. Some snails and slugs of quarantine significance to the United States. USDA Agric Res Serv 1960; 82: 1-70.
- 2. Otranto D, Traversa D. Dicrocoeliosis of ruminants: a little known fluke disease. Trends Parasitol 2003; 19: 12-15.
- Otranto D, Rehbein S, Weigl S, Cantacessi C, Parisi A, Lia RP, Olson PD. Morphological and molecular differentiation between Dicrocoelium dendriticum (Rudolphi, 1819) and Dicrocoelium chinensis (Sudarikov and Ryjikov, 1951) Tang and Tang, 1978 (Platyhelminthes: Digenea). Acta Trop 2007; 104: 91-98.
- Le Bailly M, Bouchet F. Ancient dicrocoeliosis: occurrence, distribution and migration. Acta Trop 2010; 115: 175-180.
- Otranto D, Traversa D. A review of dicrocoeliosis of ruminants including recent advances in the diagnosis and treatment. Vet Parasitol 2002; 107: 317-335.
- Morley NJ, Lewis JW. The influence of climatic conditions on long-term changes in the helminth fauna of terrestrial molluscs and the implications for parasite transmission in southern England. J Helminthol 2008; 82: 325-335.
- Gürelli G, Göçmen B. Natural infection of *Helix aspersa* (Mollusca: Pulmonata) by Dicrocoeliidae (Digenea) larval stages in Izmir, Turkey. Turkiye Parazitol Derg 2007; 31: 150-153.
- 8. Malek EA. Snail-transmitted parasitic diseases. Volume II. Boca Raton, Florida, USA. CRC Press. 1980, pp 324.
- Gıcık Y, Arslan MÖ, Kara M, Akça A. Kars İlinde kesilen koyunlarda karaciğer kelebeklerinin yaygınlığı. Kafkas Üniv Vet Fak Derg 2002; 8: 101-102.
- Biçek K, Değer S. Tatvan belediye mezbahasında kesilen koyun ve keçilerde karaciğer trematodlarının yaygınlığı. YYÜ Vet Fak

Derg 2005; 16: 41-43.

- Sevimli F, Kozan E, Köse M, Eser M. Dışkı muayenesine göre Afyonkarahisar İli koyunlarında bulunan helmintlerin yayılışı. Ankara Üniv Vet Fak Derg 2006; 53: 137-140.
- Çaya H. Adana İli mezbahalarında kesilen küçük ruminantlarda karaciğer helmint Enfeksiyonlarının şiddeti ve yayılışı. AVKAE Derg 2012; 2: 12-17.
- Karapınar A, Yıldırım A, Bişkin Z, Düzlü Ö, İnci A. Zara Yöresindeki koyunlarda fasciolosis'in koproantijen ELISA ve sedimentasyon-çinko sülfat flotasyon yöntemi ile araştırılması. Kafkas Üniv Vet Fak Derg 2002; 18(A): 7-12.
- Gül A, Aydın A. Hakkari (Yüksekova) Yöresinde kesilen kıl keçilerinde karaciğer kelebeklerinin yayılışı. Turkiye Parazitol Derg 2008; 32: 334-336.
- Sevimli F, Köse M, Kozan E, Doğan N. Afyon İli sığırlarında paramphistomosis ve distomatosisin genel durumu. Turkiye Parazitol Derg 2005; 29: 43-46.
- Umur Ş, Açıcı M. A survey on helminth infections of equines in the Central Black Sea region, Turkey. Turk J Vet Anim Sci 2009; 33: 373-378.
- Soykan E, Öge H. Türkiye'nin farklı illerinde tek tırnaklılarda karaciğer trematodlarının yaygınlığı. Turkiye Parazitol Derg 2012; 36: 152-155.
- Gürler AT, Doğanay A. Ankara ve civarında bulunan tavşanlarda solunum ve sindirim sistemi helmintlerinin yaygınlığı. Ankara Üniv Vet Fak Derg 2007; 54: 105-109.
- Değerli S, Özçelik S, Çeliksöz A. The distribution of intestinal parasites in patients presenting at the parasitology laboratory of the Cumhuriyet University. Turkiye Parazitol Derg 2005; 29: 116-119.
- 20. Çulha G. The distribution of patients with intestinal parasites presenting at the parasitology laboratory of the Mustafa Kemal University Medical Faculty. Turkiye Parazitol Derg 2006; 30: 302-304.
- Cengiz ZT, Yılmaz H, Dülger AC, Çiçek M. Human infection with *Dicrocoelium dendriticum* in Turkey. Ann Saudi Med 2010; 30: 159-161.
- Butcher AR, Grove DI. Description of the life-cycle stages of Brachylaima cribbi n. sp. (Digenea: Brachylaimidae) derived from eggs recovered from human faeces in Australia. Syst Parasitol 2001; 49: 211-221.
- 23. Butcher AR. *Brachylaima cribbi* n. sp. (Digenea. Brachylaimidae): Taxonoy life-cycle kinetics and infections in animal and human. PhD thesis. South Australia. The University of Adalaide. 2003.
- 24. Butcher AR, Talbot GA, Norton RE, Kirk MD, Cribb TH, Forsyth JR, Knight B, Cameron AS. Locally acquired *Brachylaima* sp. (Digenea: Brachylaimidae) intestinal fluke infection in two South Australian infants. Med J Aust 1996; 164: 475-478.
- 25. Butcher AR, Parasuramar P, Thompson CS, Grove DI. First report of the isolation of an adult worm of the genus *Brachylaima* (Digenea: Brachylaimidae), from the gastrointestinal tract of a human. Int J Parasitol 1998; 28: 607-610.
- 26. González-Moreno O, Gracenea M. Life cycle and description of

a new species of brachylaimid (Trematoda: Digenea) in Spain. J Parasitol 2006; 92: 1305-1312.

- 27. Segade P, Crespo C, Garcia N, Garcia-Estévez JM, Arias C, Iglesias R. *Brachylaima aspersae* n. sp. (Digenea: Brachylaimidae) infecting farmed snails in NW Spain: morphology, life cycle, pathology, and implications for heliciculture. Vet Parasitol 2011; 175: 273-286.
- 28. Segade P, Garcia-Estévez J, Arias C. Parasitic infections in mixed system-based heliciculture farms: dynamics and key epidemio-

logical factors. Parasitology 2013; 140: 482-497.

- 29. Gürelli G, Alay M, Koymalı S. Kastamonu Civarında Dağılış Gösteren *Helix lucorum* Linnaeus, 1758 (Mollusca: Pulmonata)'da Dicrocoeliid (Trematoda: Digenea) Larval Safhalarının Yaygınlığı. Turkiye Parazitol Derg 2014; 38: 37-40.
- Kalkan A. *Dicrocoelium dendriticum* (Rudolphi, 1819), Looss, 1899 in Turkey I. Field studies of intermediate and final hosts in the South Marmara Region. 1968. Brit Vet J 1971; 127: 67-75.